Was ist auffällig in diesem CT-THX:



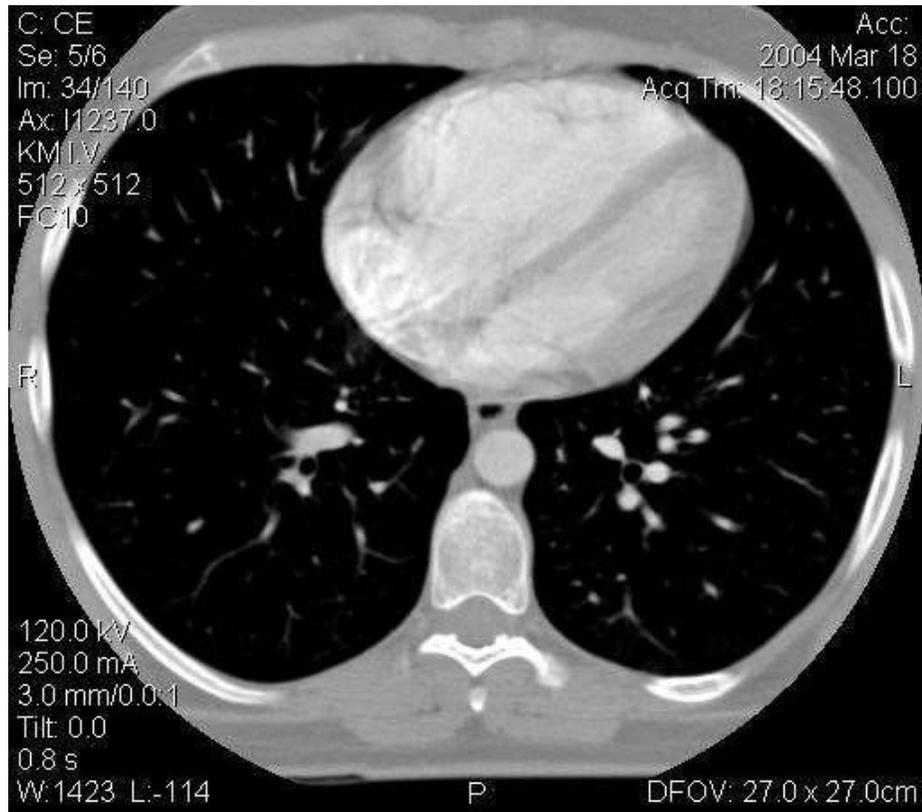

Notfälle

66 j. Pat. Mit Thoraxschmerzen und Luftnot seit 3 Stunden

Parasternale Lange Achse



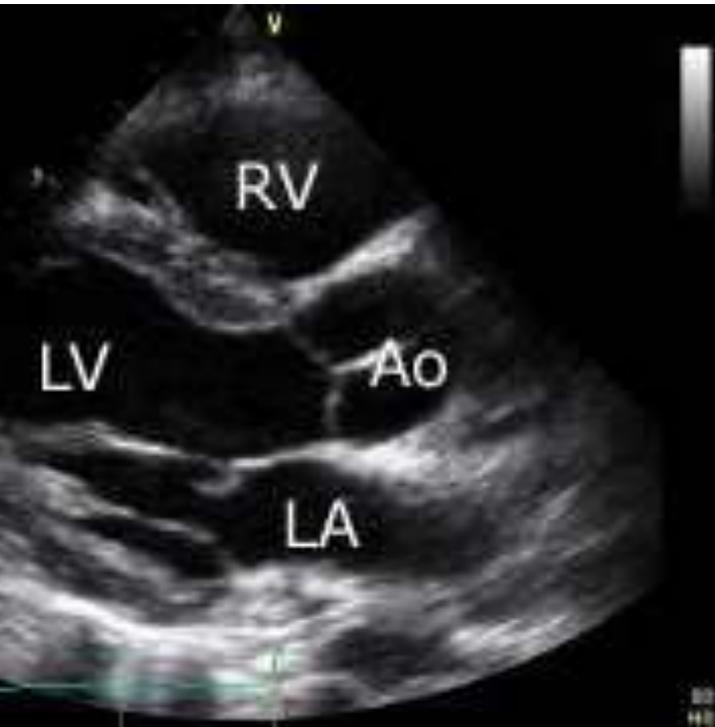

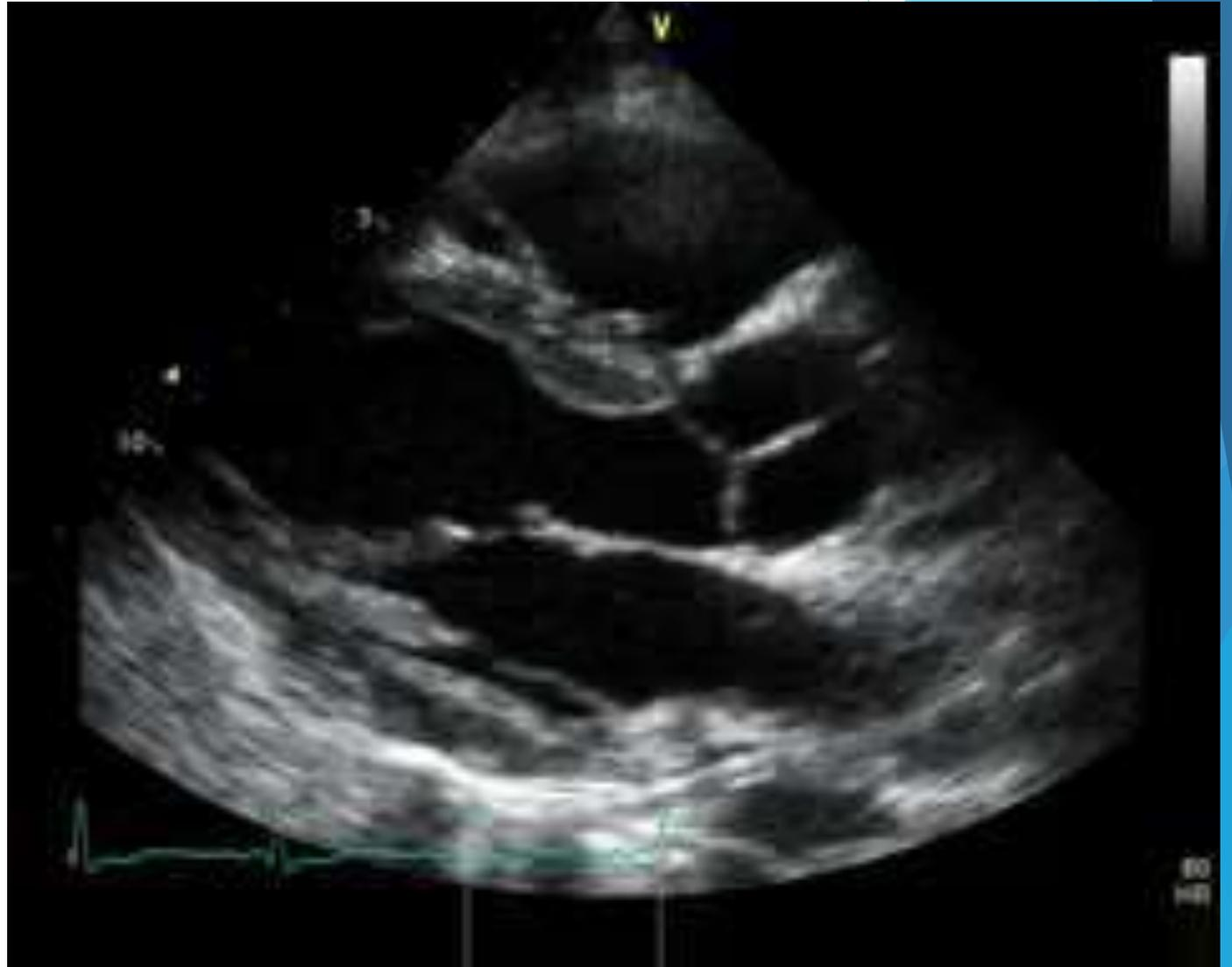

EKG

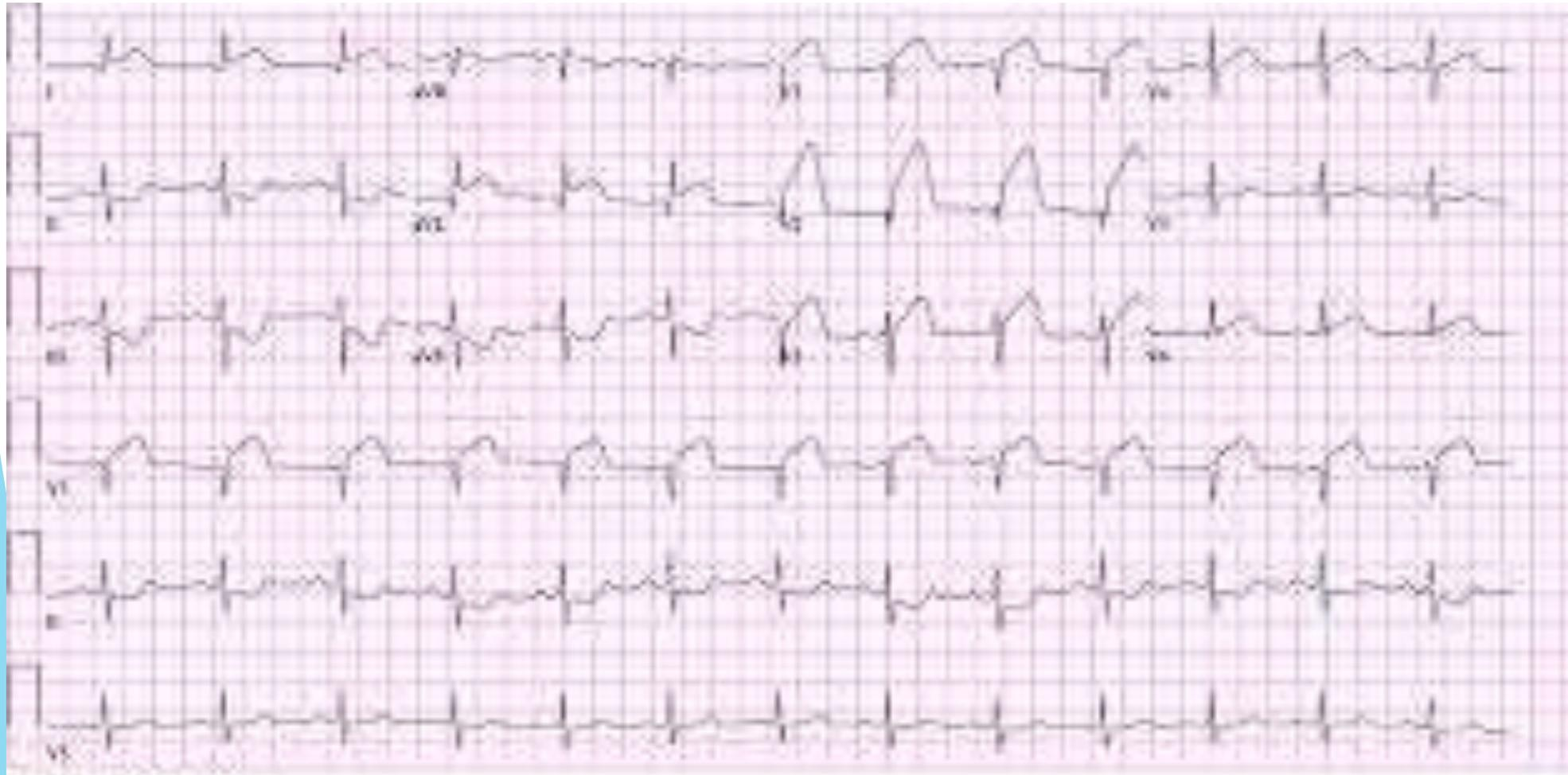

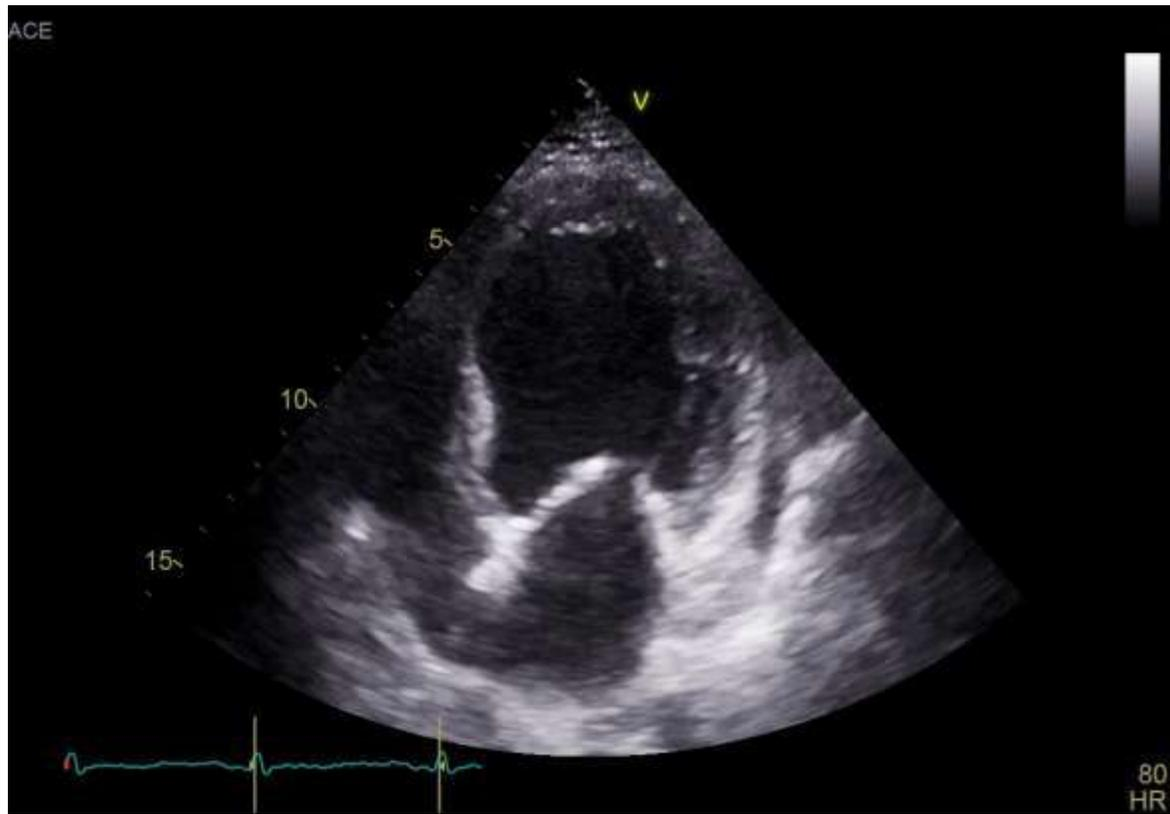

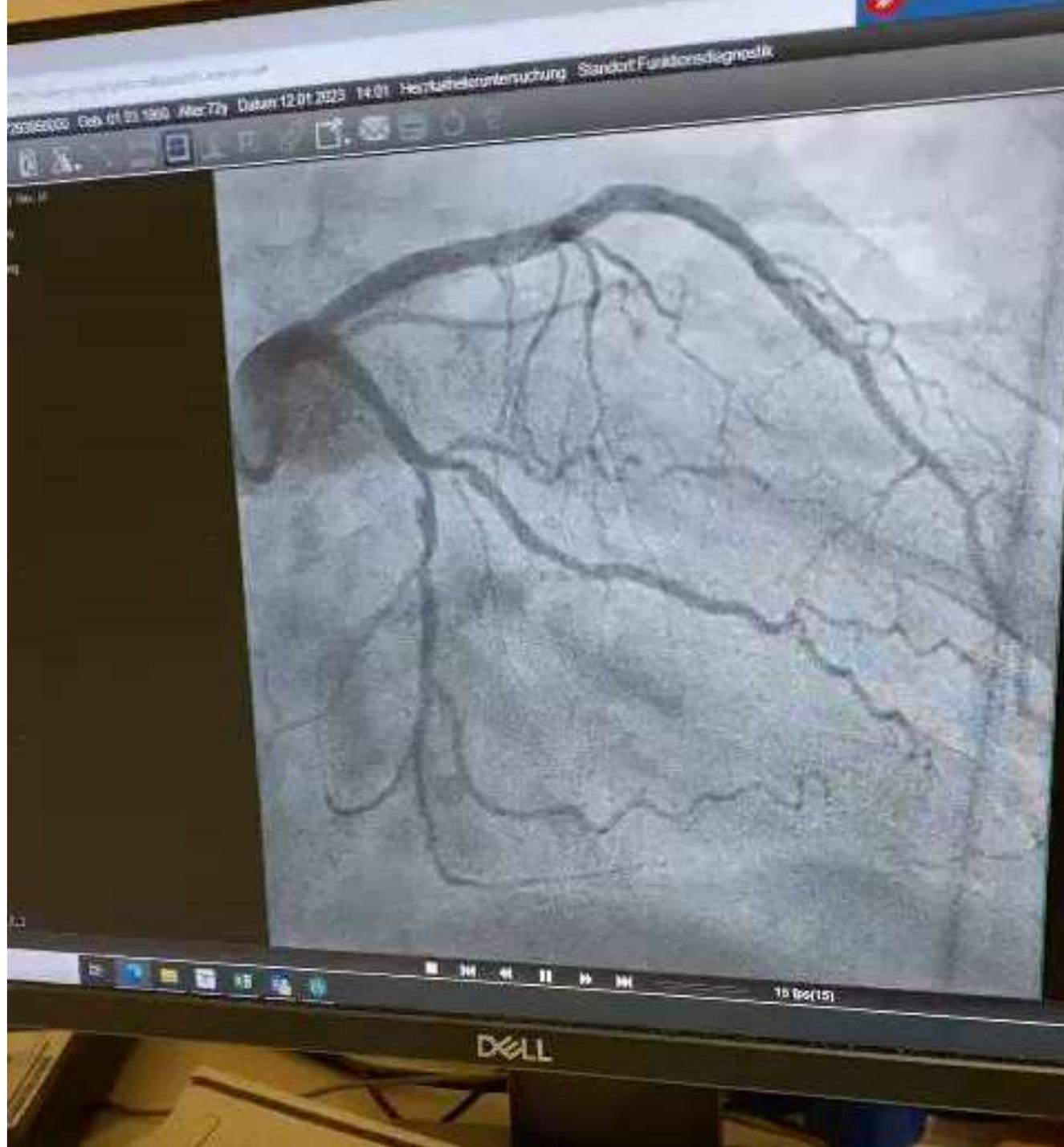

RHB







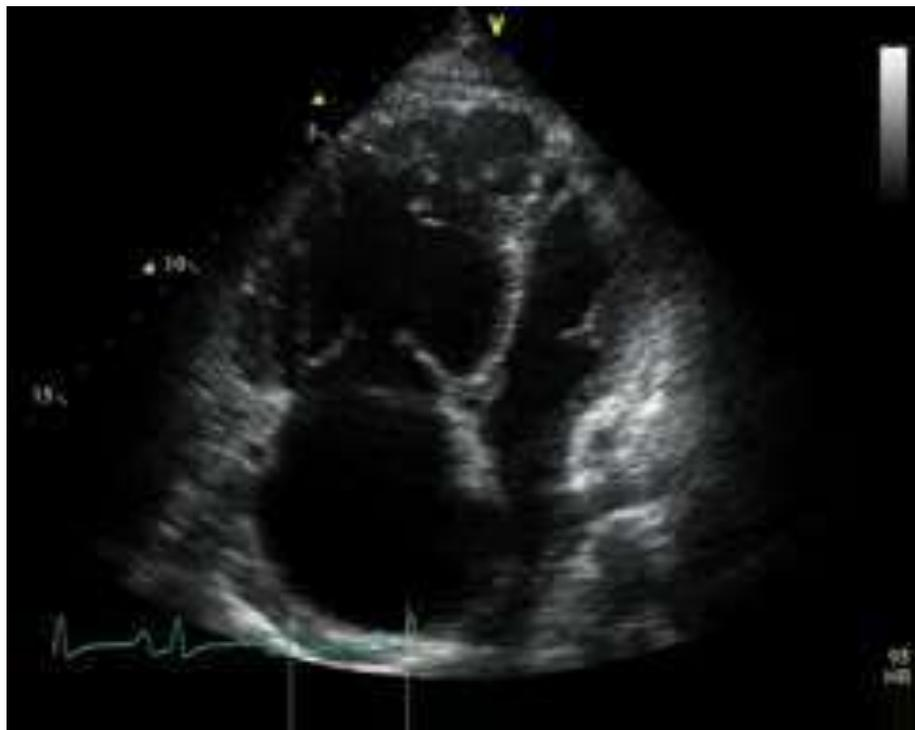

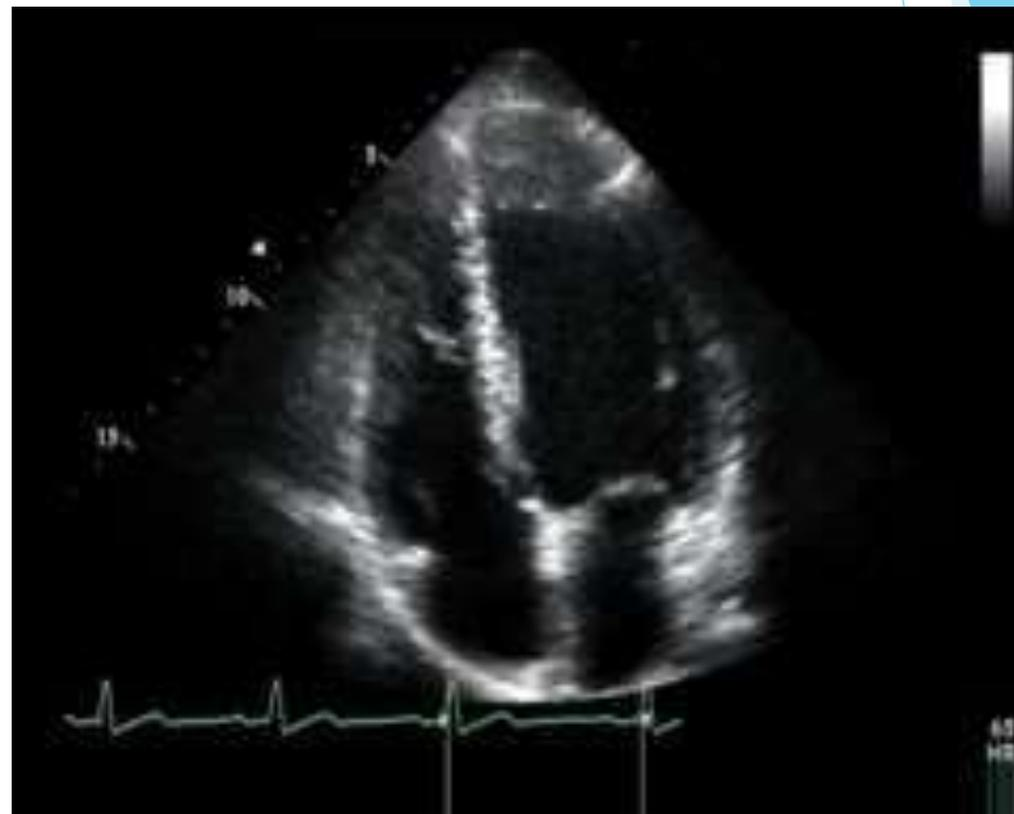

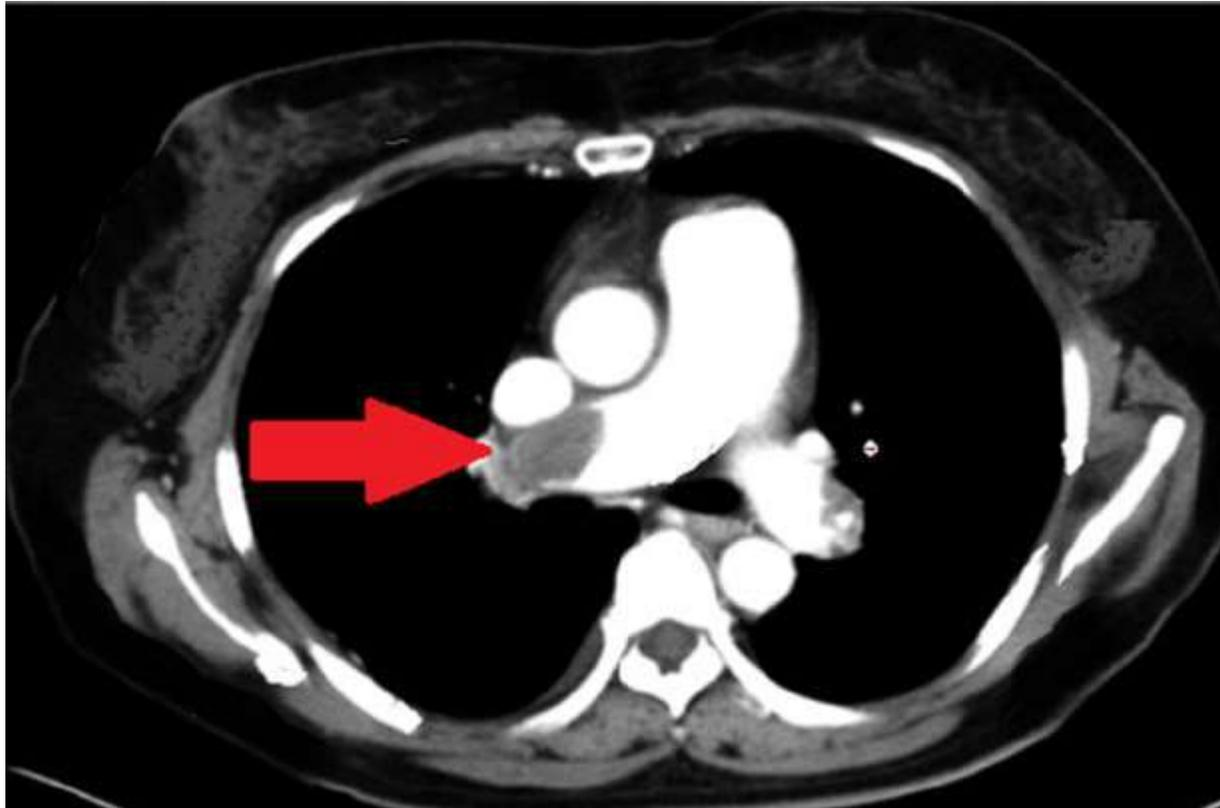

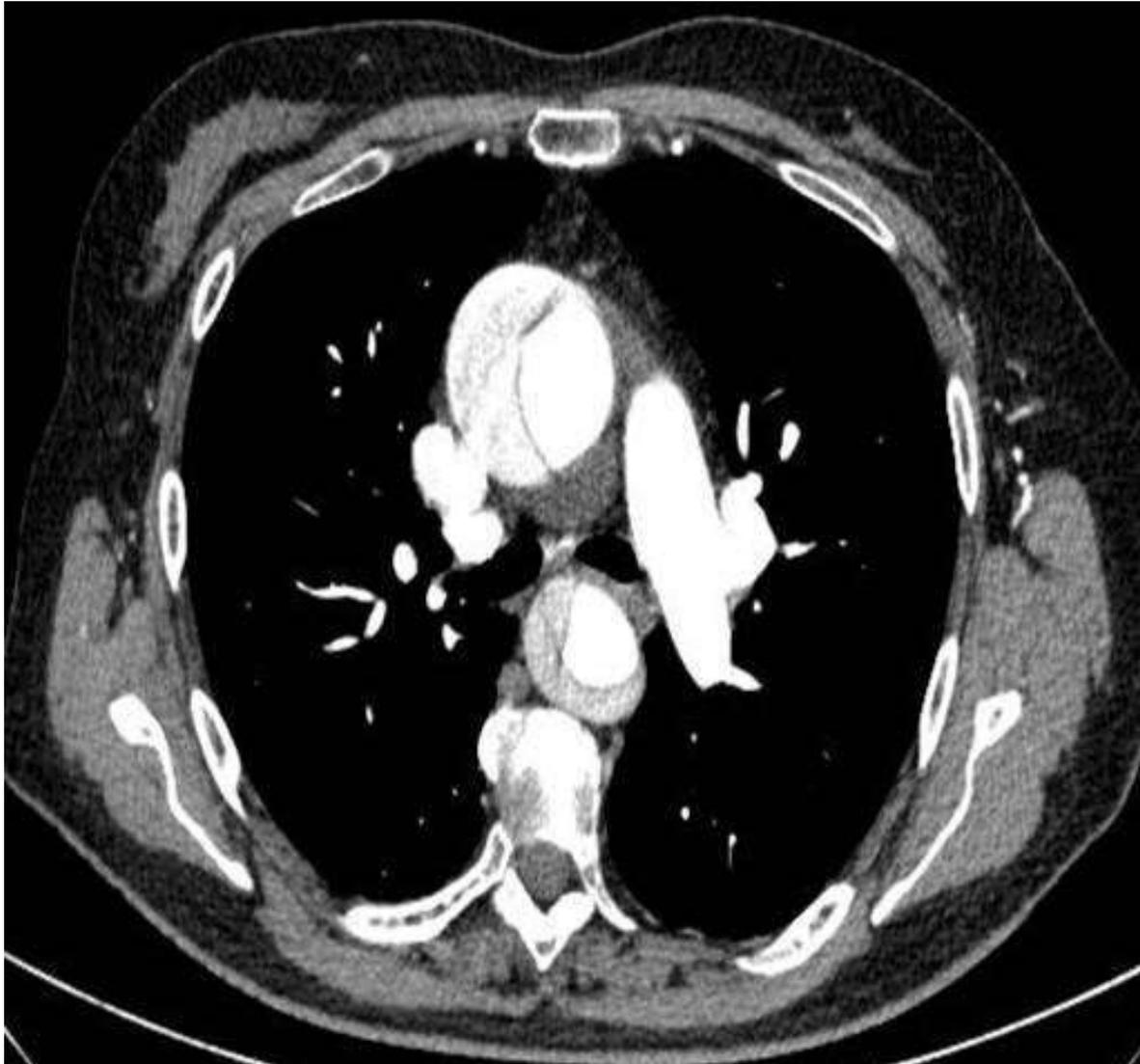

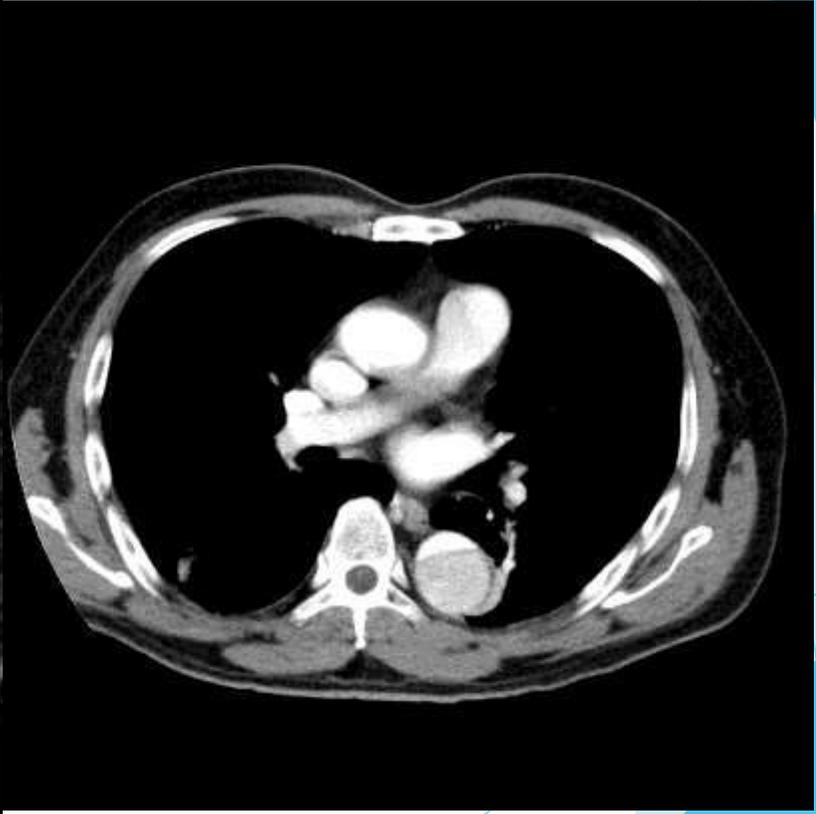

??

